

Pre-Op



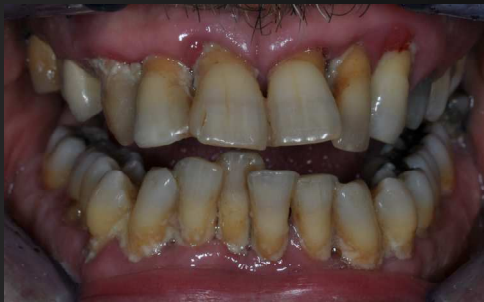

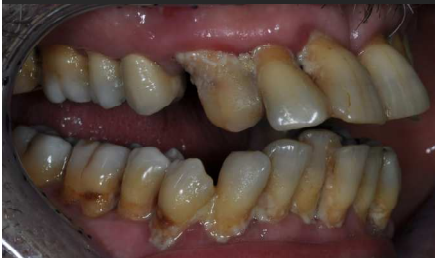

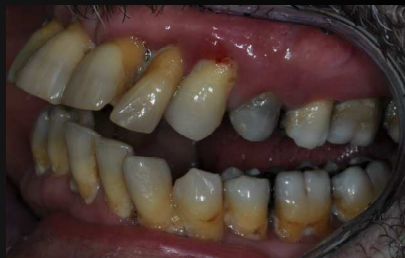

Pre-Op



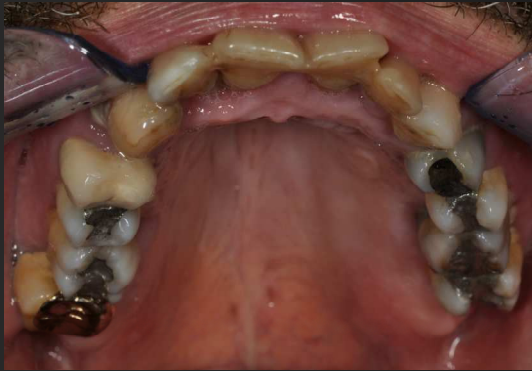

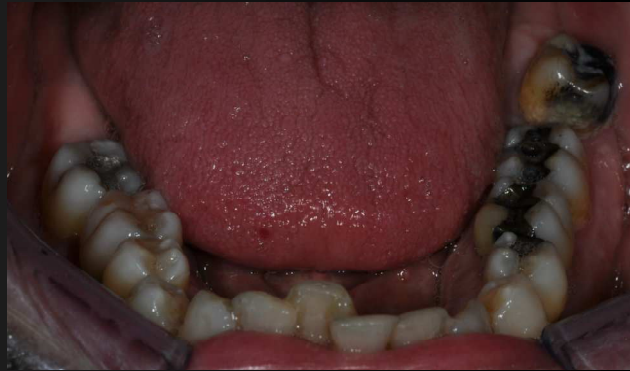

Pre-Op



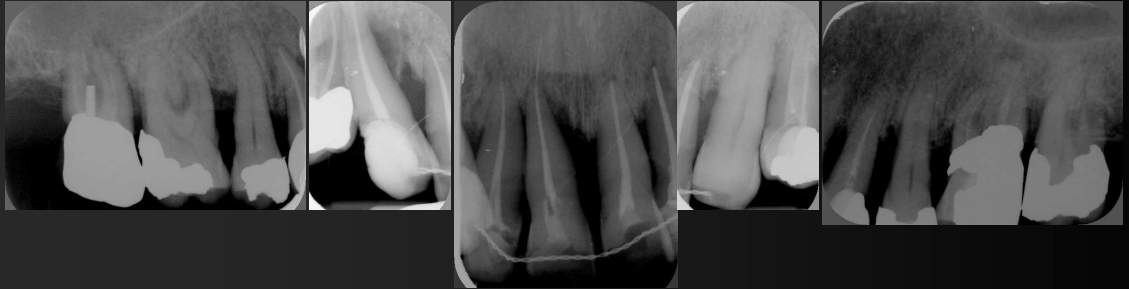

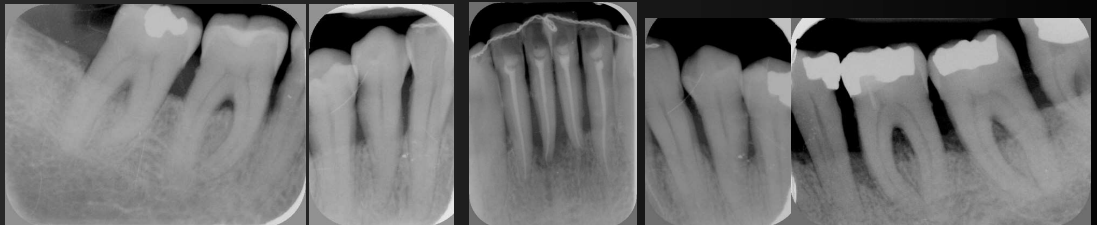

Diagnostic Mock-up



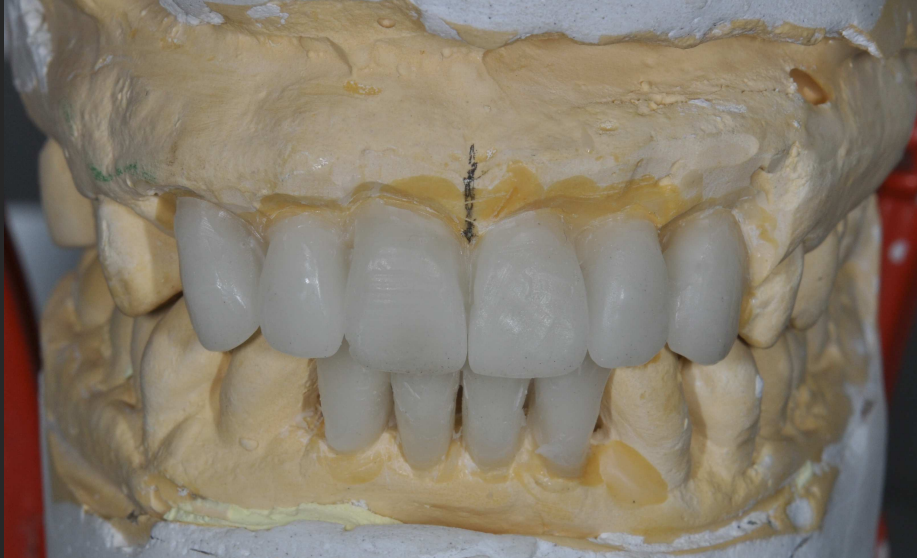

Post Superior Periodontal Surgery

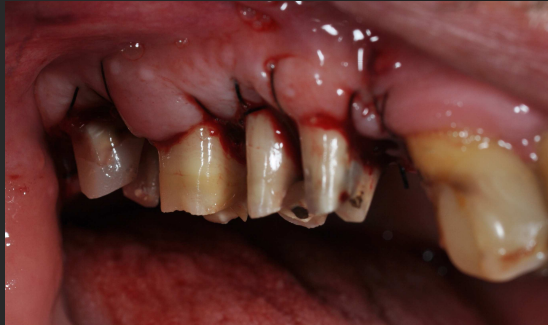

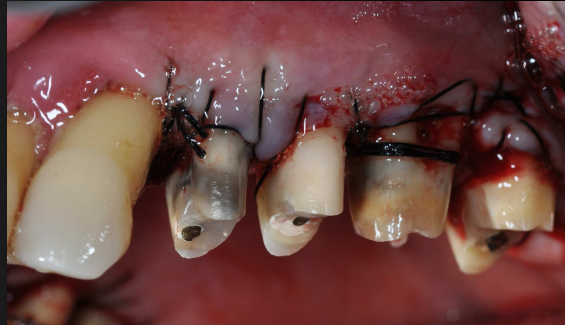

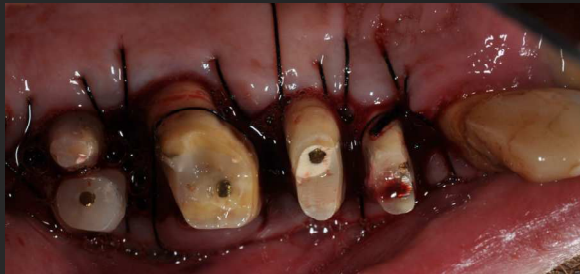

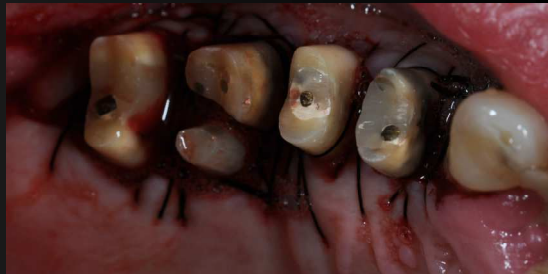

Inferior Periodontal Surgery

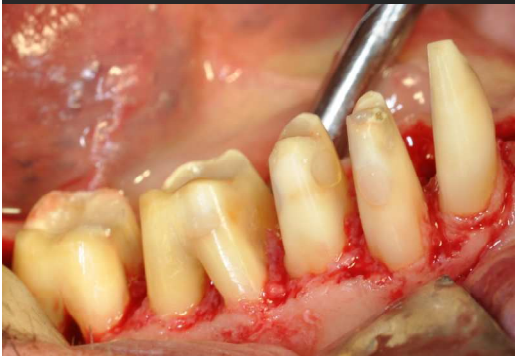

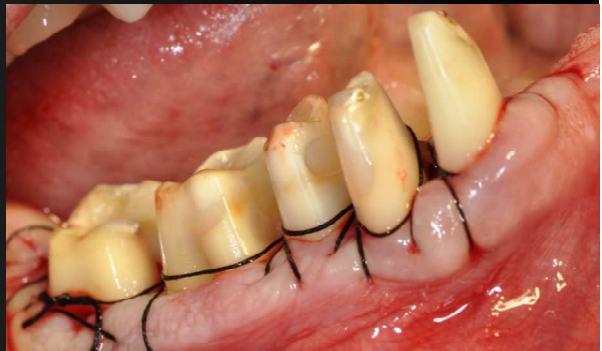

Inferior Periodontal Surgery



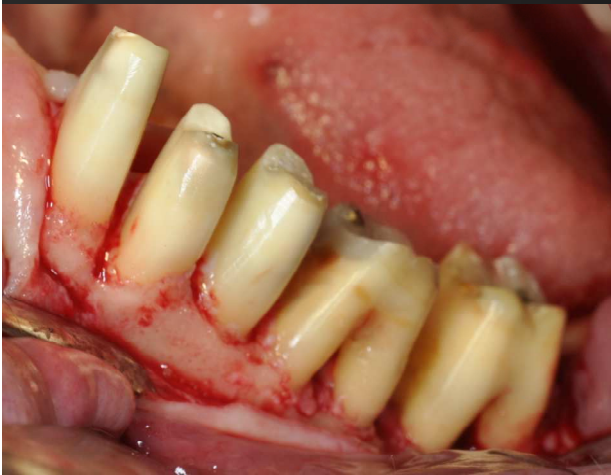

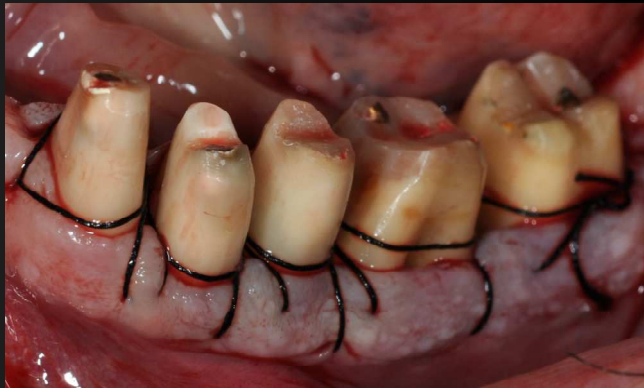

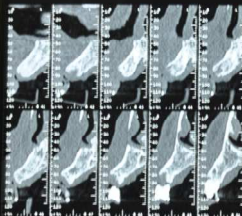

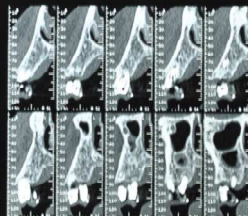

Inferior GBR and Implants Positioning: 32 and 42

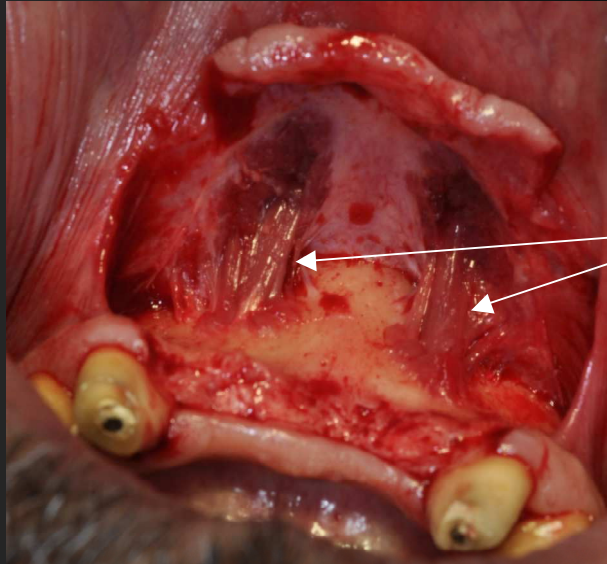

Mental
Muscles

Inferior GBR and Implants in Position 32 and 42



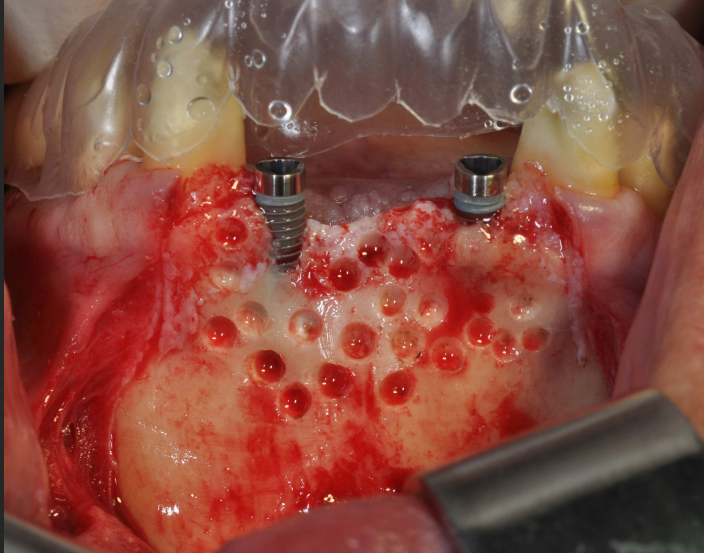

Inferior GBR and Implants in Position 32 and 42

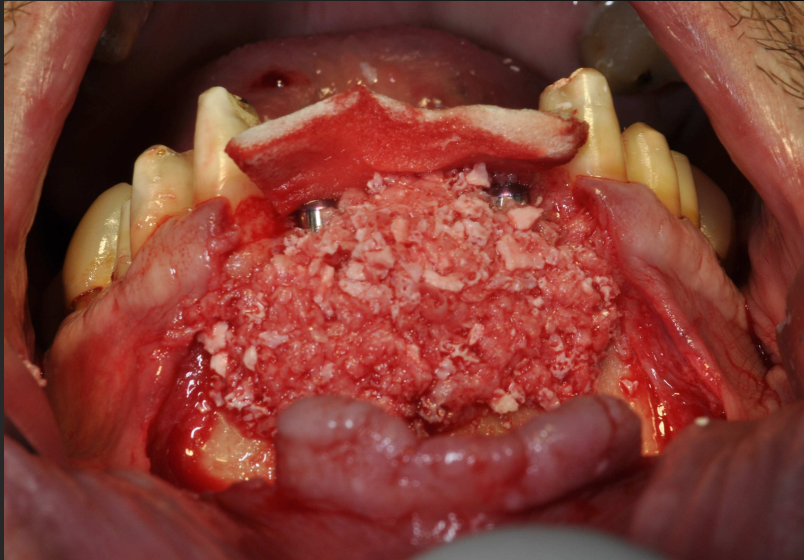

Inferior GBR and Implants in Position 32 and 42. Post-Op

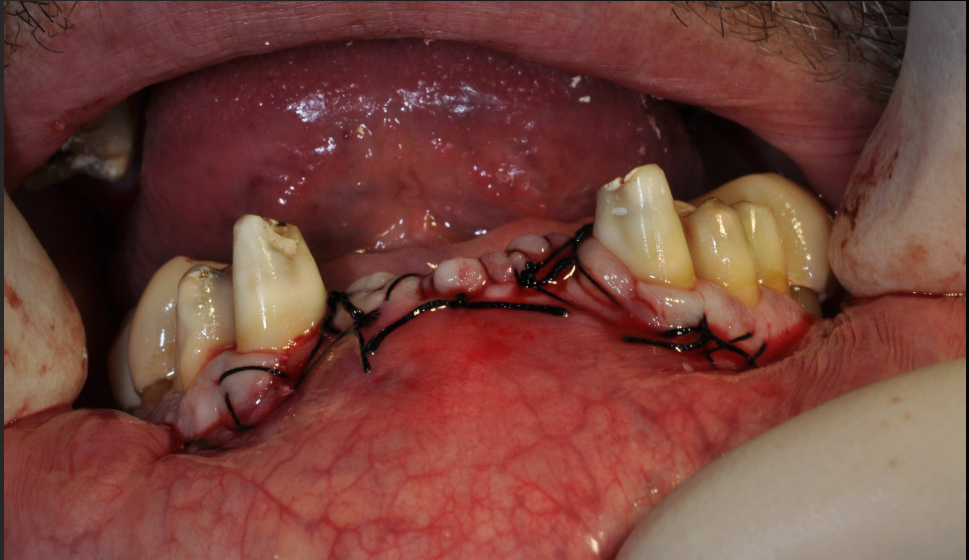

Superior Implants Positioning: 13,11,21,23

Study of the relationship between the anterior nasal spine and the incisal edge of the first maxillary incisors



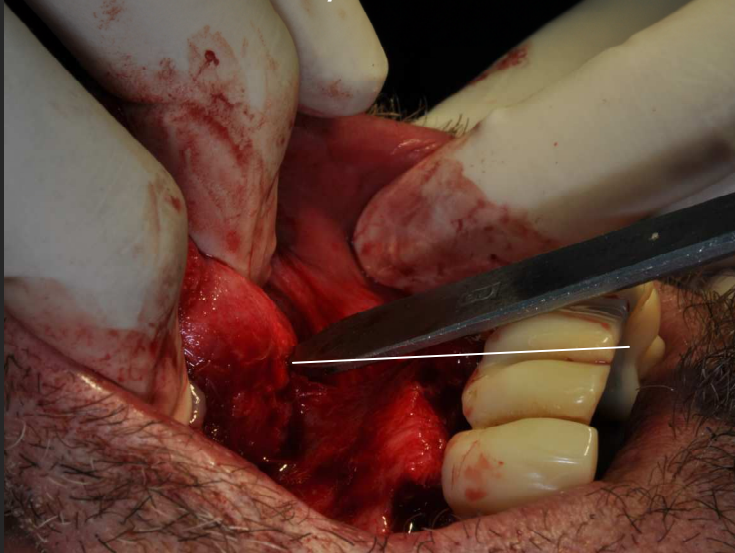

Superior Implants in Position 13,11,21,23



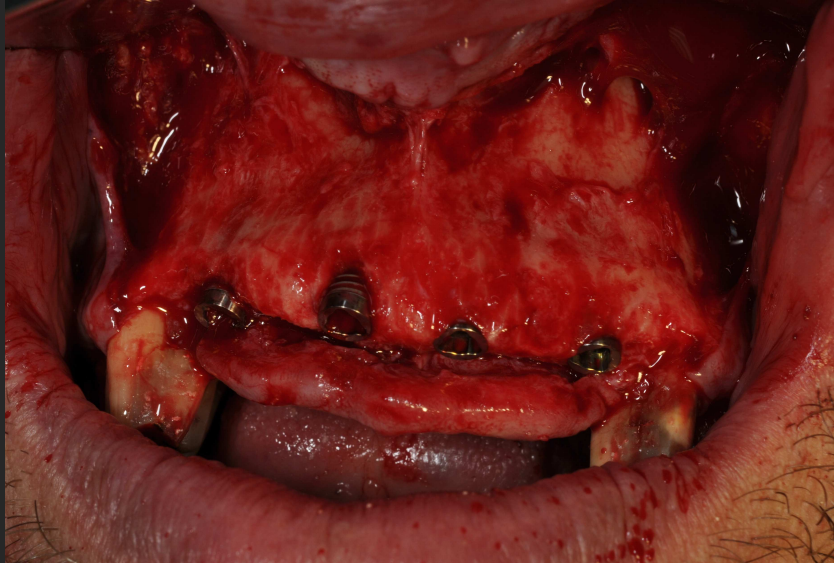

Superior Implants in Position 13,11,21,23. Post-Op



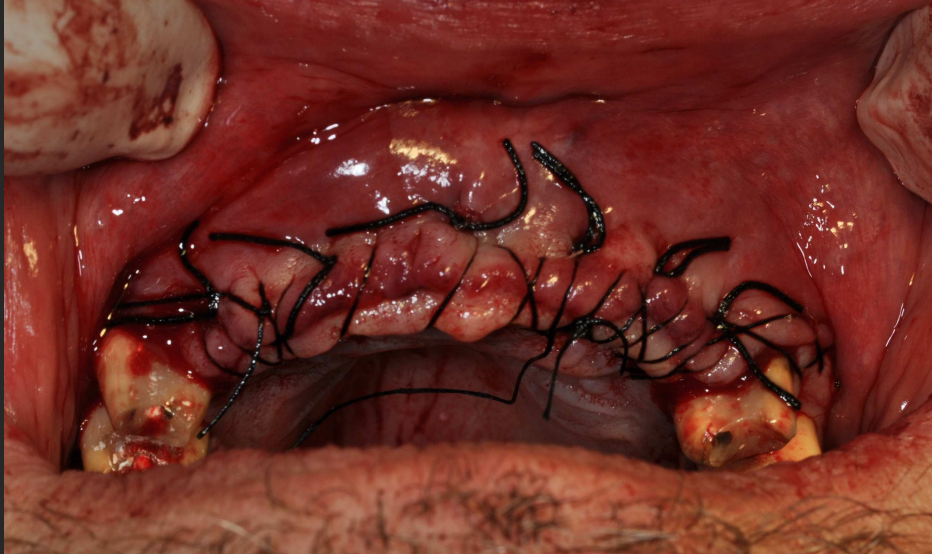

Superior Implants in Position 13,11,21,23.
Inferior GBR and Implants in Position 3.2 and 4.2
1 Month Post-Op



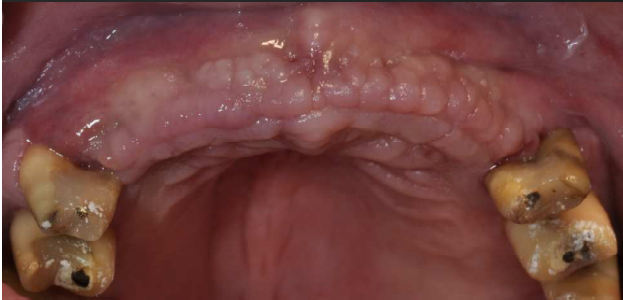

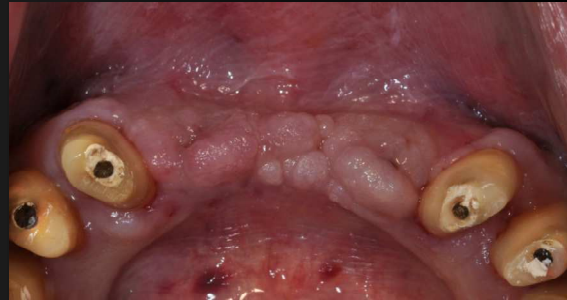

Superior Aesthetic Remarks



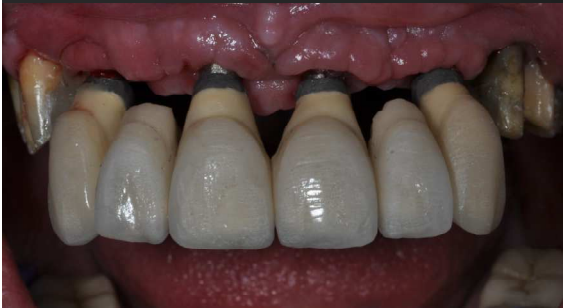

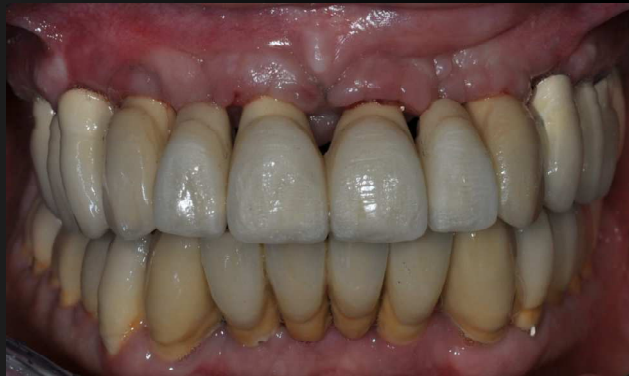

Post-Prosthetic Rehabilitation



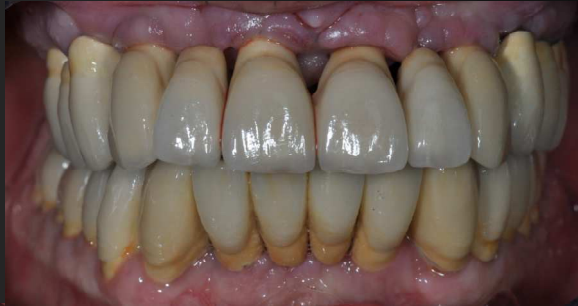

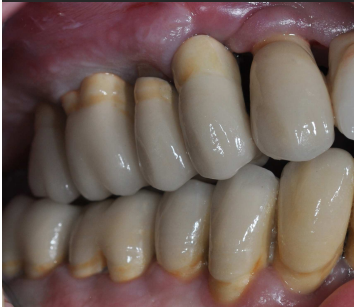

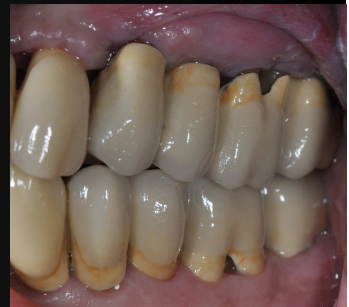

2 Months Post-Prosthetic Rehabilitation





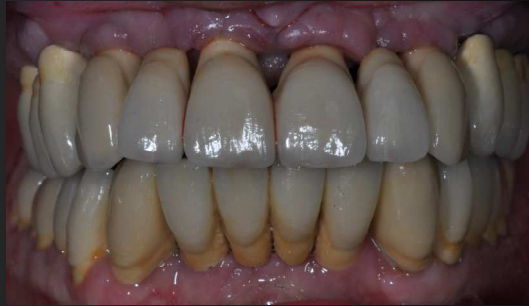

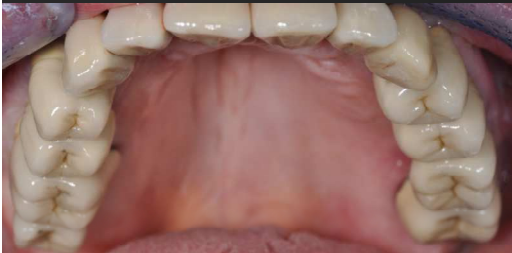

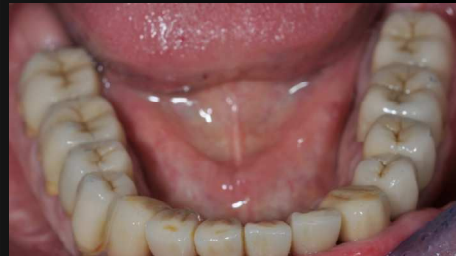

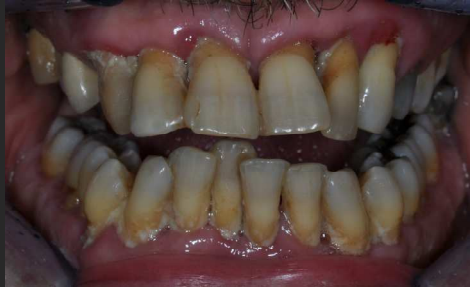

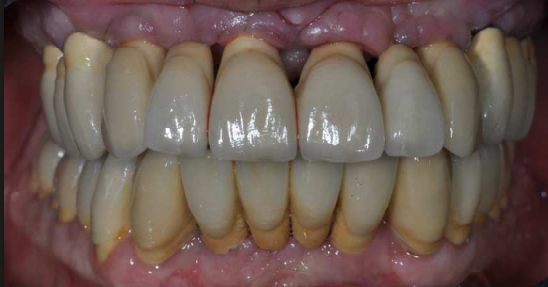

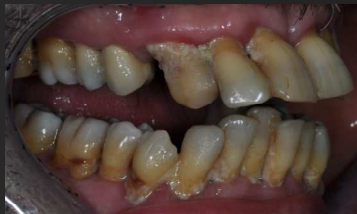

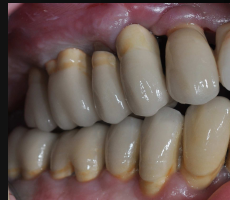

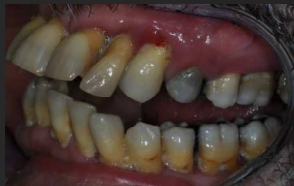

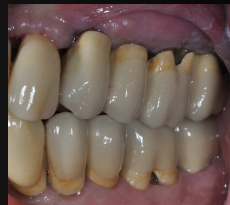

2 Months Post-
Prosthetic
Rehabilitation



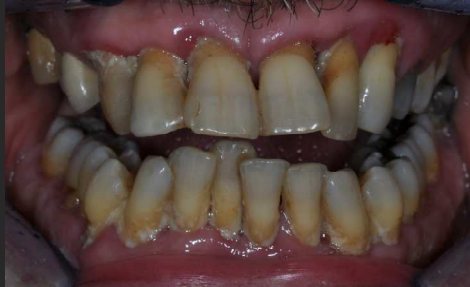

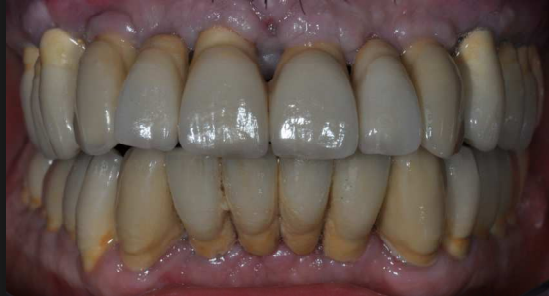

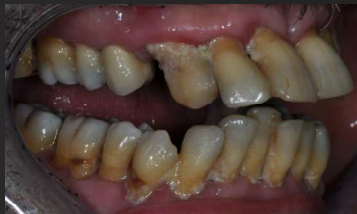

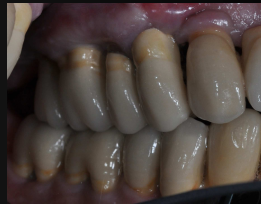

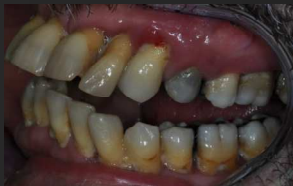

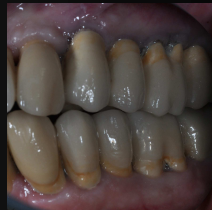

1 Year Post-
Prosthetic
Rehabilitation

1 Year Post-
Prosthetic
Rehabilitation

